CrossMark

Efficacy of magnetic sphincter augmentation in patients with large hiatal hernias

Kais A. Rona[1] · Jessica Reynolds[1] · Katrin Schwameis[1] · Joerg Zehetner[1,2] ·
Kamran Samakar[1,2] · Paul Oh[1] · David Vong[1] · Kulmeet Sandhu[1,2] ·
Namir Katkhouda[1,2] · Nikolai Bildzukewicz[1,2] · John C. Lipham[1,2,3]

Abstract

Background Magnetic sphincter augmentation (MSA) has demonstrated long-term safety and efficacy in the treatment of patients with gastroesophageal reflux (GERD), but its efficacy in patients with large hiatal hernias has yet to be proven. The aim of our study was to assess outcomes of MSA in patients with hiatal hernias ≥3 cm.

Methods We retrospectively reviewed all patients who underwent MSA at our institutions over a 6-year period. Information obtained consisted of patient demographics, symptoms of GERD, preoperative GERD Health-Related Quality-of-Life (HRQL) scores, perioperative details, and implantation of the MSA device. Primary endpoints included postoperative GERD-HRQL scores, proton-pump inhibitor (PPI) use, symptom change, and procedure-related complications. A large hiatal hernia was defined as a hernia measuring ≥3 cm by intraoperative measurement.

Results A total of 192 patients were reviewed. Median follow-up was 20 months (3–75 months). Mean GERD-HRQL scores in the overall population before and after MSA were 18.9 and 5.0, respectively ($p < 0.001$). In the majority of patients symptoms improved or resolved ($N = 177$, $p < 0.001$). Fifty-two patients (27.0 %) had a hiatal hernia ≥3 cm (range 3–7 cm). Their mean GERD-HRQL score decreased from 20.5 to 3.6 ($p < 0.001$)

following MSA. When compared to patients with smaller hernias, patients with large hiatal hernias had decreased postoperative PPI requirement (9.6 vs. 26.6 %, $p = 0.011$) and lower mean postoperative GERD-HRQL scores (3.6 vs. 5.6, $p = 0.027$). The percent of patients requiring postoperative intervention for dysphagia was similar (13.5 vs. 17.9 %, $p = 0.522$), as was the incidence of symptom resolution or improvement (98.1 vs. 91.3 %, $p = 0.118$).

Conclusion MSA in patients with large hiatal hernias demonstrates decreased postoperative PPI requirement and mean GERD-HRQL scores compared to patients with smaller hernias. The incidence of symptom resolution or improvement and the percentage of patients requiring intervention for dysphagia are similar. Short-term outcomes of MSA are encouraging in patients with gastroesophageal reflux disease and large hiatal hernias.

Acid suppression with proton-pump inhibitors (PPIs) is the first-line therapy for patients with gastroesophageal reflux disease (GERD) [1–8]. Interestingly, up to 40 % of patients remain symptomatic despite medical treatment [9–11]. Furthermore, the fundamental physiologic abnormality, an incompetent lower esophageal sphincter (LES), remains unaddressed allowing for persistent reflux of gastric contents into the distal esophagus [12, 13]. Laparoscopic nissen fundoplication is the gold-standard surgical antireflux procedure that restores LES competence by plicating it with the gastric fundus, and it is offered to patients with an inadequate response to PPIs or severe reflux disease [14–17]. The Nissen fundoplication is a technically complex procedure that permanently alters gastric anatomy and

✉ John C. Lipham
john.lipham@med.usc.edu

[1] Keck School of Medicine of USC, Los Angeles, CA, USA

[2] Department of General Surgery, Keck Hospital of USC, 1510 San Pablo St., HCC Suite 514, Los Angeles, CA 90033, USA

[3] James and Pamela Muzzy Endowed Chair in Gastrointestinal Cancer, Hoag Memorial Hospital Presbyterian, Newport Beach, CA, USA

Springer

has the potential for side effects such as gas bloat, inability to belch or vomit, and dysphagia [18]. As a consequence, less than 1 % of patients with severe GERD undergo this procedure to avoid unwanted side effects leaving a significant proportion of patients inadequately treated [19, 20]. The emergence of the magnetic sphincter augmentation (MSA) device referred to as the LINX® Reflux Management System (Torax Medical; Shoreview, MN USA) has provided a potential solution for this population of inadequately treated patients. It has shown to be a safe and efficacious alternative to LNF, with an improved side effect profile [15, 18, 21, 22]. MSA utilizes a ring of dynamic interconnected magnetic beads that augments LES pressure to minimize pathologic reflux, while preserving normal gastric anatomy. It simulates normal LES function by allowing actuation of the beads and thus expansion of the distal esophageal lumen, facilitating bolus transport. A recent multicenter institutional study has validated the long-term efficacy and safety of MSA with the LINX device at 5 years post-implantation in patients with mild to moderate reflux disease [13]. The utility of the device has yet to be evaluated in patients with more advanced disease including those with hiatal hernias measuring 3 cm or larger. The aim of our study is to evaluate short-term outcomes of MSA in patients with large hiatal hernias.

Methods

Study population

We performed a retrospective analysis of all patients who underwent MSA with LINX at the Keck Hospital of the University of Southern California (Los Angeles, CA USA) and our affiliate institution, Hoag Memorial Presbyterian (Newport Beach, CA USA), between May 2009 and December 2015. Approval was obtained from the institutional review board prior to the commencement of the study. Inclusion criteria were symptomatic GERD patients 18 years or older who were suitable surgical candidates, confirmed evidence of GERD by increased esophageal acid exposure on 24-h pH monitoring, and persistent reflux symptoms despite maximal PPI therapy. Patients with a history of esophageal or gastric surgery, esophageal/gastric cancer, esophageal stricture (or other gross anatomic abnormalities of the esophagus), esophageal dysmotility, or a known allergy to titanium were excluded from the study. Of note, the presence of Barrett's metaplasia was not an exclusion criterion although patients with evidence of dysplasia did not undergo MSA.

Symptomatic and preoperative assessment

All patients underwent evaluation with 48-h esophageal pH monitoring and upper gastrointestinal endoscopy prior to operative intervention. DeMeester scores were calculated while patients were off PPIs, and a score >14.72 was indicative of GERD [23]. A preoperative videoesophagram (VEG) or esophageal manometry was used to assess the patient's esophageal motility and identify those with a motility abnormality. Baseline GERD-HRQL scores were obtained prior to surgical therapy. The GERD-HRQL questionnaire quantifies GERD symptoms with ten questions regarding heartburn, dysphagia, and gas bloat; each scored 0–5 from least to most severe. Evidence of preoperative extraesophageal symptoms (i.e., cough, voice change, or hoarseness) or difficulty swallowing was based on patient reporting.

Postoperative assessment

Surgical outcomes were evaluated at 6 months and yearly thereafter and consisted of GERD-HRQL score, appraisal of PPI requirement, dysphagia requiring dilation, change in symptoms, and procedure-related complications. Symptom improvement or resolution was based on patient response to verbal inquiry.

Surgical procedure

LINX implantation was performed by two surgeons (JL and NB) at our two facilities using a standard protocol as previously described [19]. The size of the hiatal hernia was measured intraoperatively in a uniform fashion. Once the abdomen was insufflated, a laparoscopic grasper was used to measure the axial distance from the crura to the apex of the hernia sac. Dissection of the hernia was begun by first identifying the right crus and developing a plane between the crus and the hernia sac. Dissection in this plane allows complete reduction of the hernia sac from the mediastinum. This provided visualization of the esophagus and allowed its mobilization from the gastroesophageal junction up to the mid-hilum. Care was taken to assure there was 2–3 cm of intra-abdominal esophageal length when the esophagus was not under tension. A primary posterior cruroplasty was then performed using figure-of-eight 0-Ethibond sutures. When the hiatal repair was complete, the external circumference of the esophagus was measured at the gastroesophageal junction using a sizing tool and the appropriate LINX device was implanted using the previously published technique [19]. There were no dietary restrictions postoperatively. Following MSA implantation, PPIs were weaned off over the first postoperative month as tolerated.

Statistical analysis

Demographic, preoperative, and postoperative data were entered into a centralized database with accessibility limited to members of the research team. Continuous variables were analyzed using descriptive statistics (e.g., mean and median). Categorical variables were summarized using frequency distributions. Post-implantation outcomes were evaluated using a two-tailed paired Student's *t* test, with patients serving as their own control. Patients were stratified into two groups based on hiatal hernia size ≥3 cm or <3 cm by intraoperative measurement. A Fischer's exact test was used to evaluate differences in categorical variables between patients with large hiatal hernias (≥3 cm) and those with smaller or no hiatal hernia. Continuous variables were compared between groups using an independent samples *t* test. All statistical analyses were performed using SPSS Statistics V. 22 (IBM). Statistical significance was indicated by a *p* value ≤0.05.

Results

The study population consisted of 192 patients with a median age of 56 years (range 18–81 years). There were 103 males (53.6 %) and 89 females. Median follow-up time was 20 months (3–75 months). Median preoperative GERD-HRQL score was 19.0 (range 1–44), and mean BMI was 25.9. Laryngopharyngeal reflux symptoms were present in 38.0 % of patients, and 25.0 % of patients complained of preoperative dysphagia. Barrett's metaplasia was present in 45 patients, none of whom had evidence of dysplasia. Fifty-two patients (27.1 %) had an intraoperative measured hiatal hernia of 3 cm or larger (range 3–7 cm). Median follow-up time for patients with large hiatal hernias was 12 months (range 3–24 months). Patients were divided into two groups; those with hiatal hernias measuring 3 cm or larger and those with hiatal hernias less than 3 cm in size or no hernia. Demographics and GERD characteristics were compared between groups (Table 1). Patients in the large hiatal hernia group were older, had a longer duration of GERD symptoms, a higher preoperative DeMeester score, and a higher incidence of esophagitis.

The overall population showed a significant reduction in the mean GERD-HRQL score following MSA (18.9 vs. 5.0, *p* < 0.001) and 92.2 % had resolution or improvement of their symptoms. Mean GERD-HRQL score decreased from 20.5 to 3.6 (*p* < 0.001) in patients with large hiatal hernias following MSA. Patients with large hiatal hernias had a lower PPI requirement (*p* = 0.011) compared to those with smaller hernias, although the rate of symptom improvement (*p* = 0.118) and dysphagia requiring intervention (*p* = 0.522) were similar (Fig. 1).

Patients with large hiatal hernias had a significant decrease in postoperative GERD-HRQL score (3.6 vs. 5.6, *p* = 0.027) compared to those with smaller or no hernia (Fig. 2). Major intraoperative or postoperative complications did not occur in either group. Three patients had the device explanted, none of whom were in the large hiatal hernia group. The reason for removal was the development of a subsequent gastric cancer in one patient and persistent GERD symptoms in two patients. In the latter, the removed device was exchanged for a smaller size in one and replaced with a Nissen fundoplication in the other. Both patients reported improved symptom control with the remedial procedure.

Discussion

Magnetic sphincter augmentation with LINX augments the LES preventing pathologic reflux while preserving gastroesophageal anatomy. Long-term safety and efficacy trials have demonstrated a significant reduction in post-MSA quality-of-life scores, an 87 % elimination in PPI use at 3 years, and a favorable side effect profile [15]. MSA implantation in patients with uncomplicated reflux has demonstrated equivalent efficacy in symptomatic reflux control with less gas bloat symptoms when compared to patients who underwent fundoplication in a propensity matched-pair analysis of 100 patients [19]. The aforementioned studies excluded patients with hiatal hernias larger than 3 cm.

Although previous studies have confirmed the efficacy of MSA in uncomplicated reflux, the current study is the first to evaluate the utility of LINX MSA in patients with characteristics of severe GERD, specifically large hiatal hernias. Of particular interest is that patients who had large hiatal hernias also had a longer duration of GERD, higher preoperative 24-h pH scores, and a greater incidence of esophagitis. Despite having more advanced disease, there was a higher PPI elimination rate and a lower mean postoperative GERD-HRQL score in patients with large hiatal hernias. Symptom improvement or resolution was similar between the two groups (98.1 vs. 91.3 %, *p* = 0.118), and there was no significant difference in the incidence of dysphagia requiring intervention (13.5 vs. 17.9 %, *p* = 0.522).

The improved outcomes in patients with large hiatal hernias may reflect the integral role of the crura, in addition to LES augmentation, in lower esophageal barrier function. In a study by Woodward et al., hiatal herniorrhaphy was compared to Nissen fundoplication in patients with concomitant hiatal hernias and reflux esophagitis [24]. In this study, 127 patients underwent crural repair alone, while 103 matched patients underwent fundoplication alone

Table 1 Comparison of demographics and preoperative GERD characteristics

Preoperative characteristics	Hiatal hernia <3 cm (N = 140)	Large hiatal hernia ≥3 cm (N = 52)	p value
Age, years	49.8	64.3	<0.001
Sex, % of patients			0.871
Male	54.3 %	51.9 %	
Female	45.7 %	48.1 %	
BMI, kg/m^2	25.6	26.7	0.148
Preoperative GERD-HRQL score	18.6	20.5	0.264
GERD duration, years	10.6	15.8	0.002
Preoperative Dysphagia, % of patients	26.4 %	18.4 %	0.398
DeMeester score	39.3	52.4	0.047
Esophagitis, % of patients			0.012
None	70.7 %	47.4 %	
Class A	25.0 %	34.2 %	
Class B	2.9 %	13.2 %	
Class C	0.7 %	5.2 %	
Class D	0.7 %	0.0 %	
LPR, % of patients	36.8 %	42.1 %	0.574
Barrett's metaplasia, % of patients	20.0 %	33.3 %	0.082

BMI body mass index, *GERD* gastroesophageal reflux disease, *GERD-HRQL* GERD health-related quality-of-life score, *LPR* laryngopharyngeal reflux

Fig. 1 Comparison of postoperative GERD outcomes between groups. *PPI* proton-pump inhibitor
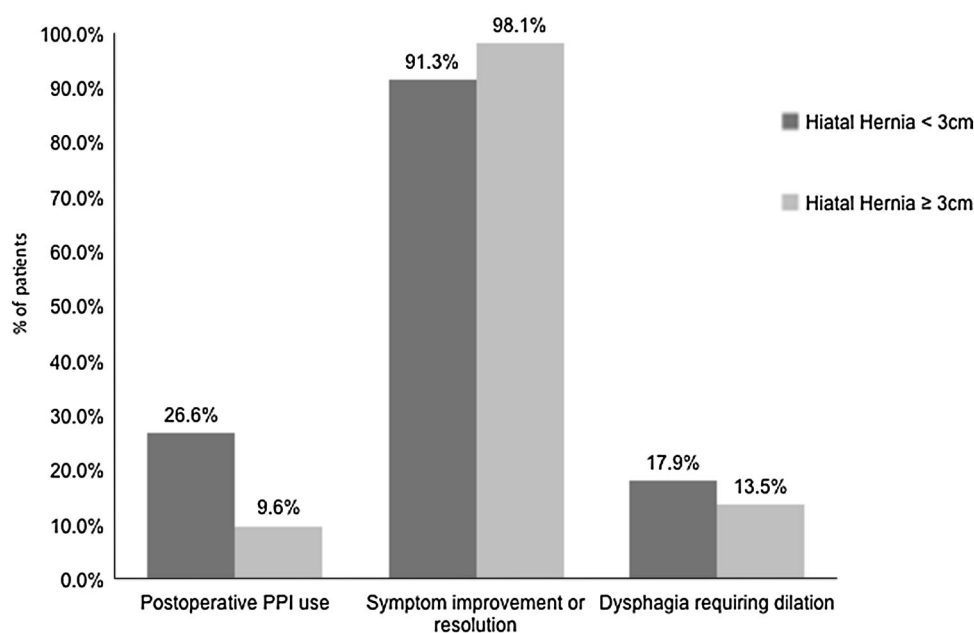
without crural repair. Esophageal reflux confirmed by pH measurement occurred in 54 % of patients in the crural repair only group and 49 % of the Nissen group, suggesting that crural repair may be as important as LES reinforcement in reflux control. A separate study evaluated the individual contributions of crural closure and Nissen fundoplication to LES pressure and length using intraoperative high-resolution manometry [25]. They found that crural closure had a greater contribution to increasing LES pressure, while Nissen fundoplication contributed more to intra-abdominal LES length. A more recent study by Pandolfino et al. [26] suggested that the radial separation of the crura may be even more important than the LES or axial displacement of the hiatal hernia in barrier function.

Fig. 2 Comparison of preoperative and postoperative GERD-HRQL scores. *GERD-HRQL* GERD health-related quality-of-life score
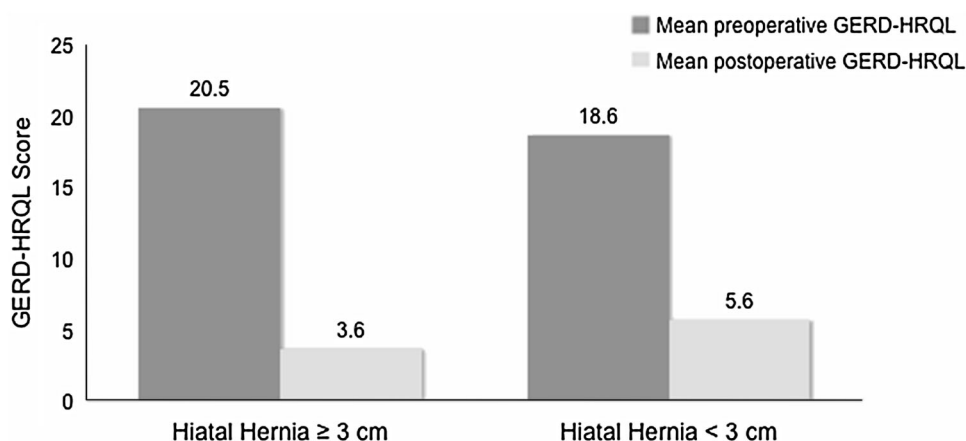
The principle emerging from these reports and our experience is that maintaining a 2–3 cm intra-abdominal length, deterring the effacement of the LES without altering the anatomy of the gastroesophageal junction, and obtaining a proper and sustained closure of the hiatus are the essential components of the GERD barrier function [24, 25].

Hiatal herniorrhaphy clearly appears to be imperative in patients with LES incompetence and large hiatal hernias, but what defines a large hiatal hernia and how we measure this is unclear. In one study, hiatal hernias 3 cm or larger were correlated with an LES of shorter length and lower pressure suggesting that a hernia begins to effect esophageal function when it is 3 cm or larger [27]. Another study demonstrated a higher incidence of hiatal hernias measuring 2 cm or larger on endoscopy in patients with Barrett's metaplasia when compared to controls with or without esophagitis [28]. Thus, the exact size at which a hiatal hernia may alter LES function is unknown. Furthermore, there are no preoperative or intraoperative modalities of hiatal hernia measurement that are consistently accurate and uniformly utilized across studies. In the present study, we used an intraoperative axial measurement from the crura to the apex of the hernia sac to approximate hiatal hernia size. Koch et al. [29] demonstrated that preoperative evaluation of hernia size with barium did not correlate with the presence or size of an intraoperative hiatal defect in patients undergoing paraesophageal hernia repair.

Intraoperative detection of hiatal hernias can also be problematic. It is not uncommon for a surgeon to be misled by what appears to be normal-appearing hiatal anatomy on initial intraoperative inspection and a "hidden" hiatal hernia be missed. During the course of the hiatal dissection, a hernia can then be uncovered that is "telescoping" up thru what appeared to be normal crura. Because of this potential for missing "hidden" hiatal hernias, it is our practice to perform a complete hiatal dissection and crural repair when any of the preoperative testing or intraoperative modalities suggests the presence of a hernia of any size.

The Achilles heel of hiatal hernia repair is recurrence. When it occurs, it commonly leads to the return of reflux and esophagitis. In the current study, the repair consisted of dissecting out and reducing the hernia, performing a posterior closure of the crura using figure-of-8, 0 permanent sutures, maintaining 2–3 cm of esophagus in the abdomen, and implanting the LINX MSA device to deter the effacement of the LES. With this repair, there have been no symptomatic recurrences at a median follow-up time of 12 months. We recognize this is short follow-up as long-term studies of laparoscopic paraesophageal hiatal hernia repair demonstrate recurrence rates exceeding 50 % irrespective of the use of mesh [30]. Furthermore, patients in our study did not undergo routine postoperative VEG or endoscopy unless indicated by persistent postoperative symptoms. Consequently, asymptomatic recurrences may have been missed. Our findings, however, are encouraging in regard to a new surgical approach to GERD patients with large hiatal hernias. We hypothesize that recurrent hernia rates with LINX are likely to be few due to the fibrous encapsulation of the device. The fibrotic reaction around the hiatus is likely to create its own "circumferential biologic mesh" which inherently reinforces the crural repair. The potential role of additional mesh in the prevention of hiatal hernia recurrence is controversial as it may restrict the dynamic nature of the device.

There are several limitations to our study. Data were gathered retrospectively and is potentially subject to both selection and information biases as this review spanned over a 6-year period. After successful introduction of the LINX device into our clinical practice, our understanding of its potential for patients with large hiatal hernias evolved and we began expanding our patient selection to those with hiatal hernias ≥3 cm over the last 2 years of our study. Thus, patients in our large hiatal hernia group had a shorter

follow-up time compared to those in our control group. Consequently, the improved postoperative outcomes with respect to PPI requirement and GERD-HRQL scores seen in our large hiatal hernia group may be secondary to a relatively shorter follow-up period. Long-term follow-up with objective postoperative measures of reflux and screening for hiatal hernia recurrence are required to confirm the durability of MSA in this patient population. Although our results are encouraging and may broaden the application of MSA, prospective trials comparing MSA and Nissen fundoplication will be needed to reveal the optimal surgical therapy in patients with gastroesophageal reflux and large hiatal hernias.

Conclusion

Magnetic sphincter augmentation in patients with large hiatal hernias demonstrates improved outcomes with respect to postoperative PPI requirement and mean GERD-HRQL scores. The incidence of symptom resolution or improvement and dysphagia requiring intervention are similar to patients with smaller or no hiatal hernia. Short-term outcomes of MSA are encouraging in patients with gastroesophageal reflux disease and large hiatal hernias.

Compliance with ethical standards

References

1. Richter JE, Campbell DR, Kahrilas PJ, Huang B, Fludas C (2000) Lansoprazole compared with ranitidine for the treatment of nonerosive gastroesophageal reflux disease. Arch Intern Med 160:1803–1809

2. Blom H (1997) Omeprazole vs ranitidine in the management of patients with heartburn. Gastroenterology 112(4):A73

3. Jones RH, Baxter G (1997) Lansoprazole 30 mg daily versus ranitidine 150 mg b.d. in the treatment of acid-related dyspepsia in general practice. Aliment Pharmacol Ther 11:541–546

4. Huang J-O, Hunt RH (1998) Meta-analysis of comparative trials for healing erosive esophagitis (EE) with proton pump inhibitors (PPIS) and H_2-receptor antagonists (H_2RAs). Gastroenterology 114:A154–A155

5. Sontag SJ, Kogut DG, Fleischmann R, Campbell DR, Richter J, Robinson M, McFarland M, Sabesin S, Lehman GA, Castell D (1997) Lansoprazole heals erosive reflux esophagitis resistant to histamine H2-receptor antagonist therapy. Am J Gastroenterol 92(3):429–437

6. Sontag SJ, Kogut DG, Fleischmann R, Campbell D, Richter J, Haber M (1996) Lansoprazole prevents recurrence of erosive reflux esophagitis previously resistant to H2-RA therapy. Am J Gastroenterol 91:1758–1765

7. Robinson M, Campbell DR, Sontag S, Sabesin SM (1995) Treatment of erosive reflux esophagitis resistant to H2-receptor antagonist therapy: lansoprazole, a new proton pump inhibitor. Dig Dis Sci 40:590–597

8. Chiba N, De Gara CJ, Wilkinson JM, Hunt RH (1997) Speed of healing and symptom relief in grade II to IV gastroesophageal reflux disease: a meta-analysis. Gastroenterology 112(6):1798–1810

9. Bonavina L, DeMeester T, Fockens P, Dunn D, Saino G, Bona D, Lipham J, Bemelman W, Ganz RA (2010) Laparoscopic sphincter augmentation device eliminates reflux symptoms and normalizes esophageal acid exposure: one- and 2-year results of a feasibility trial. Ann Surg 252:857–862

10. Kahrilas PJ, Boeckxstaens G, Smout AJ (2013) Management of the patient with incomplete response to PPI therapy. Best Pract Res Clin Gastroenterol 27:401–414

11. Patti MG (2016) An evidence-based approach to the treatment of gastroesophageal reflux disease. JAMA Surg 151(1):73–78

12. Louie BE, Farivar AS, Schultz D, Brennan C, Valliéres E, Aye RW (2014) Short-term outcomes using magnetic sphincter augmentation versus Nissen fundoplication for medically resistant gastroesophageal reflux disease. Ann Thorac Surg 98:498–505

13. Ganz RA, Edmundowicz SA, Taiganides PA, Lipham JC, Smith CD, DeVault KR, Horgan S, Jacobsen G, Luketich JD, Smith CC, Schlack-Haerer SC, Kothari SN, Dunst CM, Watson TJ, Peters J, Oelschlager BK, Perry KA, Melvin S, Bemelman WA, Smout AJ, Dunn D (2015) Long-term outcomes of patients receiving a magnetic sphincter augmentation device for gastroesophageal reflux. Clin Gastroenterol Hepatol. doi:10.1016/j.cgh.2015.05.028

14. Stefanidis D, Hope WW, Kohn GP, Reardon PR, Richardson WS, Fanelli RD (2010) Guidelines for surgical treatment of gastroesophageal reflux disease. Surg Endosc 24:2647–2669

15. Ganz RA, Peters JH, Horgan S, Bemelman WA, Dunst CM, Edmundowicz SA, Lipham JC, Luketich JD, Melvin WS, Oelschlager BK, Schlack-Haerer SC, Smith CD, Smith CC, Dunn D, Taiganides PA (2013) Esophageal sphincter device for gastroesophageal reflux disease. N Engl J Med 368:719–727

16. Fuchs KH, Babic B, Breithaupt W, Dallemagne B, Fingerhut A, Furnee E, Granderath F, Horvath P, Kardos P, Pointner R, Savarino E, Van Herwaarden-Lindeboom M, Zaninotto G (2014) EAES recommendations for the management of gastroesophageal reflux disease. Surg Endosc 28:1753–1773

17. Müller-Stich BP, Linke GR, Senft J, Achtstätter V, Müller PC, Diener MK, Warschkow R, Marra F, Schmeid BM, Borovicka J, Fischer L, Zerz A, Gutt CN, Büchler MW (2015) Laparoscopic mesh-augmented hiatoplasty with cardiophrenicopexy versus laparoscopic Nissen fundoplication for the treatment of gastroesophageal reflux disease: a double-center randomized controlled trial. Ann Surg 262(5):721–727

18. Riegler M, Schoppman SF, Bonavina L, Ashton D, Horbach T, Kemem M (2015) Magnetic sphincter augmentation and fundoplication for GERD in clinical practice: one-year results of a multicenter, prospective observational study. Surg Endosc 29:1123–1129

19. Reynolds JL, Zehetner J, Wu P, Shah S, Bildzukewicz N, Lipham JC (2015) Laparoscopic magnetic sphincter augmentation vs laparoscopic Nissen fundoplication: a matched-pair analysis of 100 patients. J Am Coll Surg 221:123–128

20. Finks JF, Wei Y, Birkmeyer JD (2006) The rise and fall of antireflux surgery in the United States. Surg Endosc 20:1698–1701

21. Lipham JC, DeMeester TR, Ganz RA, Bonavina L, Saino G, Dunn DH, Fockens P, Bemelman W (2012) The LINX(R) reflux management system: confirmed safety and efficacy now at 4 years. Surg Endosc 26:2944–2949

22. Lipham JC, Taiganides PA, Louie BE, Ganz RA, Demeester TR (2015) Safety analysis of first 1000 patients treated with magnetic sphincter augmentation for gastroesophageal reflux disease. Dis Esophagus 28(4):305–311

23. Johnson LF, Demeester TR (1974) Twenty-four-hour pH monitoring of the distal esophagus: a quantitative measure of gastroesophageal reflux. Am J Gastroenterol 62(4):325–332

24. Woodward ER, Thomas HF, McAlhany JC (1971) Comparison of crural repair and Nissen fundoplication in the treatment of esophageal hiatus hernia with peptic esophagitis. Ann Surg 173(5):782–792

25. Louie BE, Kapur S, Blitz M, Farivar AS, Vallières E, Aye RW (2013) Length and pressure of the reconstructed lower esophageal sphincter is determined by both crural closure and Nissen fundoplication. J Gastrointest Surg 17(2):236–243

26. Pandolfino JE, Kim H, Ghosh SK, Clarke JO, Zhang Q, Kahrilas PJ (2007) High-resolution manometry of the EGJ: an analysis of crural diaphragm function in GERD. Am J Gastroenterol 102:1056–1063

27. Patti MG, Goldberg HI, Arcerito M, Bortolasi L, Tong J, Way LW (1996) Hiatal hernia size affects lower esophageal sphincter function, esophageal acid exposure, and the degree of mucosal injury. Am J Surg 171(1):182–186

28. Cameron AJ (1999) Barrett's esophagus: prevalence and size of hiatal hernia. Am J Gastroenterol 94:2054–2059

29. Koch OO, Schurich M, Antoniou SA, Spaun G, Kaindlstorfer A, Pointner R, Swanstrom LL (2014) Predictability of hiatal hernia/defect size: is there a correlation between pre- and intraoperative findings? Hernia 18(6):883–888

30. Oelschlager BK, Pellegrini CA, Hunter JG, Brunt ML, Soper NJ, Sheppard BC, Polissar NL, Neradilek MB, Mitsumori LM, Rohrmann CA, Swanstrom LL (2011) Biologic prosthesis to prevent recurrence after laparoscopic paraesophageal hernia repair: long-term follow-up from a multicenter, prospective, randomized trial. J Am Coll Surg 213(4):461–468